

Date: 26.04.2025; 1404/02/06

Patient's Name: M.F

Responsible Physician: Dr. Omranipour

Patient presentation:

49 Y/O F presented with 3 cm mass in right breast

CNB: invasive ductile carcinoma + mucinous carcinoma

ER+ PR+ HER-2+++ Ki-67: 10%

Genetic testing: no pathologic variant

WBBS: positive uptake in scapula and SI joint

The patient underwent neoadjuvant chemotherapy and Skin sparing mastectomy subsequently

Pathology was suggestive of multicentric mucinous carcinoma

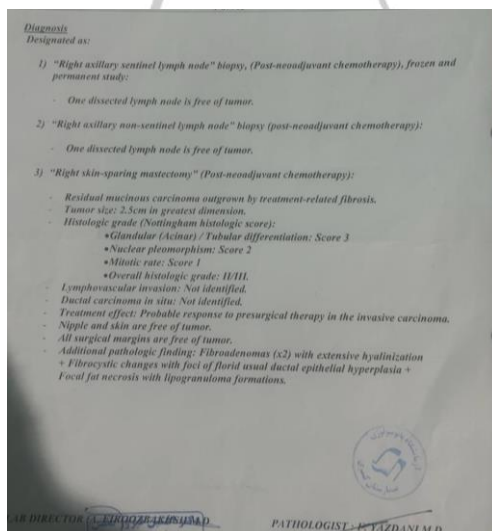

Question?

Best plan?

Recommended plan:

Radiotherapy consult