Date:26.04.2025;1404/02/06

Patient's Name: F.CH

Responsible Physician: Dr. Mohaghegh

## Patient presentation:

44 Y/O F presented with axillary mass

Normal MG

US:

52mm mass in right Axilla B5

**Breast NL** CNB: IDC G3

ER: 90% PR: 5% HER2: neg Ki67: 80%

MRI was performed



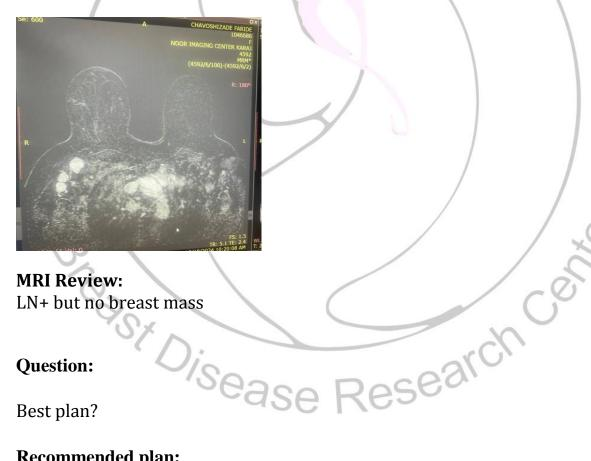

## MRI Review:

LN+ but no breast mass

## **Question:**

Best plan?

## Recommended plan:

Axillary cup