

Date: 26.04.2025; 1404/02/06

Patient's Name: K.V

Responsible Physician: Dr. Foroutan

Patient presentation:

25 Y/O F

1404/8:

49cm 80c left breast mass

CNB:

Triple negative breast cancer Ki-67 15%

Ln: inv+

Ct scans:

Right and left lung nodules + invasion of tumor to pectorals major muscle
NAC

WBBS:

Active bone lesion in sternum

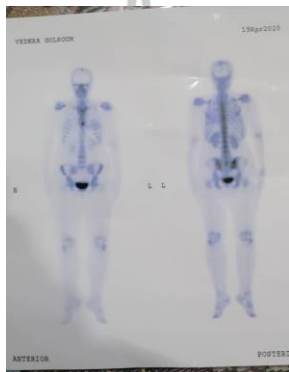

Ct:

Lung nodules but tumor size has shrunk by 10% the patient insists on having surgery

Question:

Best plan?

Recommended plan:

No surgical intervention is needed due to multiple metastasis Continue chemotherapy