Date: 17.05.2025; 1404/02/27

Patient's Name: A.S

Responsible Physician: Dr. Hashemifard

Patient presentation:

47 Y/O in screening US

US: 98 mm mass in 2oc left breast

Multiple LAP

MG: asymmetry in uoq of left breast

CNB: IDC G2 ER92% **PR:** 58% **HER2**: 2+--> FISH- **KI67**: 94%

WBBS (1403/10): Multiple bone mets

NACT

WBBS (1404/02):

Activity In left breast and axilla and multiple sclerotic bone lesions **Sclerotic bone lesions:**



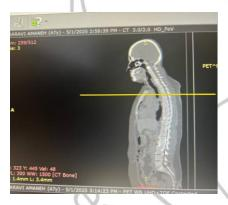

Inactive pelvic lesions:



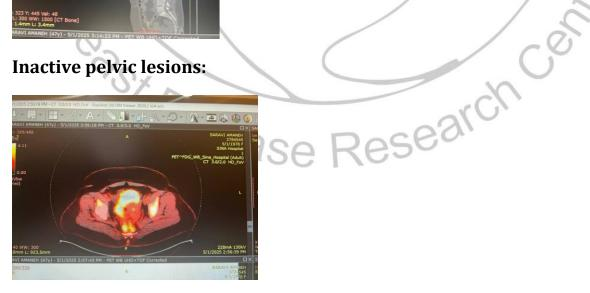

Question:

Best plan?

Recommended plan:

