

Date:24.05.2025;1404/03/03

Patient's Name: M.A

Responsible Physician: Dr. Moosavi

Patient presentation:

56 Y/O woman With right breast Cancer

IDC G2 Ln: inv

ER: 30% **PR:** 80% **HER-2** neg **Ki-67:**50%

The patient underwent neoadjuvant chemotherapy and MRM after wards

Permanent pathology:

2mm residue G2

Margins: ok

SLNB: 2/7

The patient was referred for adjuvant XRT

But developed multiple skin lesions:



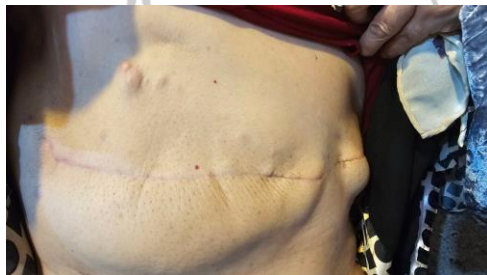

Question:

Best plan?

Recommended plan:

Skin lesions excision