Date:07.06.2025;1404/03/17

Patient's Name: V.B

Responsible Physician: Dr. Jalaiefard

Patient presentation:

73 Y/O woman presented with right breast cancer (probably IBC)

PMH: HTN and Parkinsons

Rt 20mm mass + LAP

CNB: IDC G2

ER: neg PR: neg HER2:+++



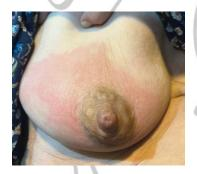

Liver mets:





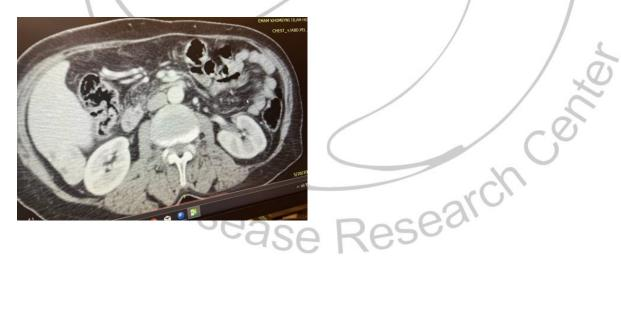

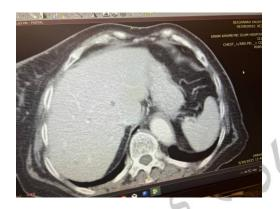

WBBS: no active lesions

Question: Best plan?

Recommended plan:

Systemic treatment line transition

do Sisease Research Cerit