

Date:24.05.2025;1404/03/03

Patient's Name: M.SH

Responsible Physician: Dr. Sarkarde

Patient presentation:

44Y/O woman presented with redness in left breast

Diagnosed as inflammatory breast cancer

Left breast: ILC

Left axilla: positive

Right breast intra mammary LN: multiple lymphovascular invasions

Left breast:



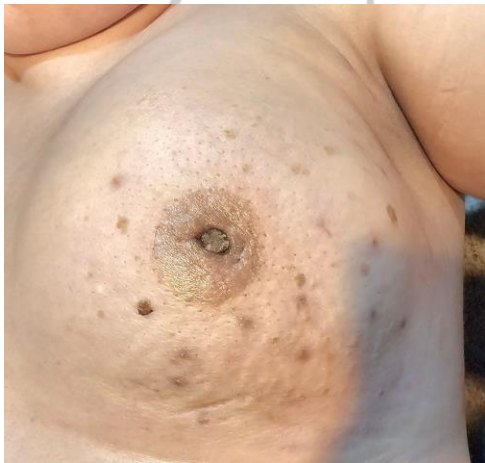

CT scans:

Probable bone mets in sternum L1
Ribs and sacrum)

Question:

Best plan?

Recommended plan:

Bone scan