

Date: 26.04.2025; 1404/02/06

Patient's Name: S.A

Responsible Physician: Dr. Sarkardeh

Patient presentation:

39 Y/O F presented with Neglected mass since a year ago

1404/11:

Normal imaging

Skin lesions in Esfand and Farvardin 1404

Skin biopsy: metastatic carcinoma

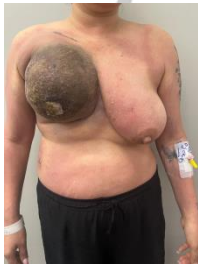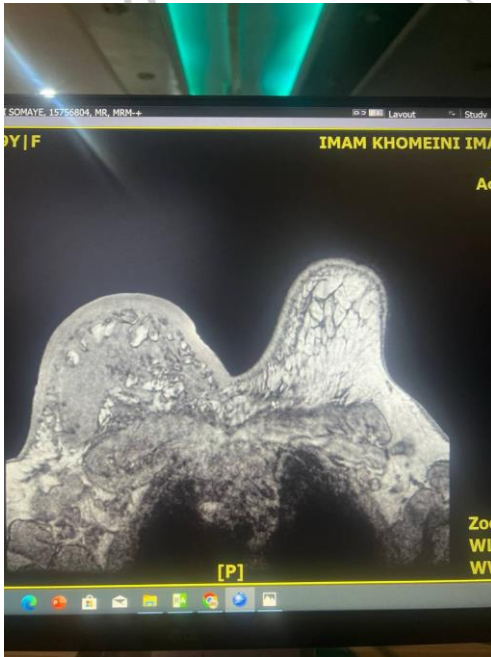

Question:

Best plan?

Recommended plan:

Repeat Skin biopsy and neoadjuvant chemotherapy

