

Date: 10.5.2025; 1404/02/20

Patient's Name: T.S

Responsible Physician: Dr. Miri

Patient presentation:

47 Y/O woman presented with right nipple skin thickness and itching

US: small irregular mass + skin thickness in right nipple

MG: microcalcifications and focal asymmetry in right nipple

Shave Bx results: mild hyperkeratotic and low papillomatosis epidermal hyperplasia



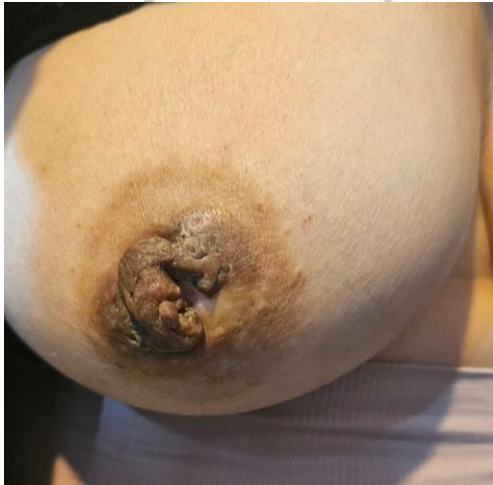

Question:

Best plan?

Recommended plan:

Target US and CNB in possible