

**Date:** 17.05.2025; 1404/02/27

**Patient's Name:** F.KH

**Responsible Physician:** Dr. Sarkardeh

**Patient presentation:**

54 Y/O woman

**FH:** neg

**Screening US:** 6mm oval 11oc right breast (B4b)

**CNB:** PASH

**Pathology after lumpectomy:** LCIS classic type (4cm) + multiple areas of florid type and LCIS with comedo necrosis

Margins: ok

**MRI Review:**



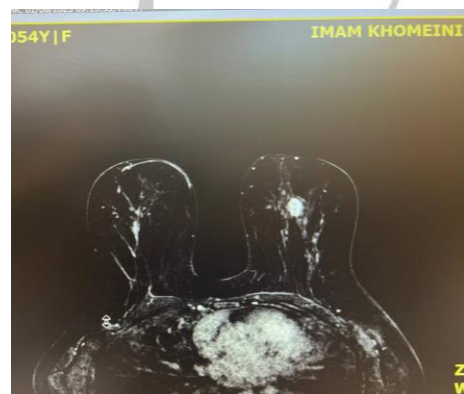

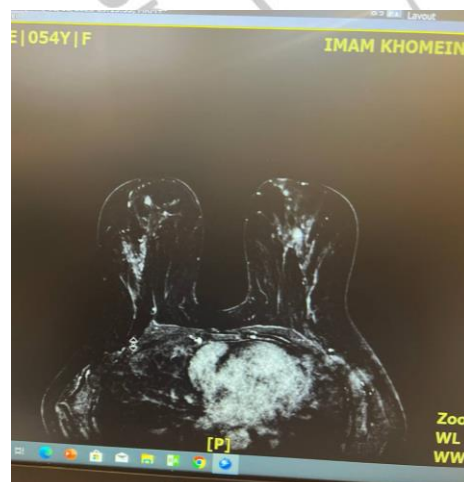

**Question:**  
Best plan?

**Recommended plan:**  
Left side mass BX And Tamoxifen and pathology review

