Date: 10.5.2025; 1404/02/20

Patient's Name: M.Y

Responsible Physician: Dr. Sarkardeh

Patient presentation:

45 Y/O presented with Left breast cancer

14mm 3oc midzone + 10mm 8 oc

LAP

IDC G2

ER: 100% PR:10% HER2: neg KI67:20%

Permanent pathology: **T:** 1.6 cm 1.4cm 0.7 cm

Margins: free **LN:** 7/11

After the surgery:

WBBS:

Increase uptake in body of sternum, highly suspicious for bone mets



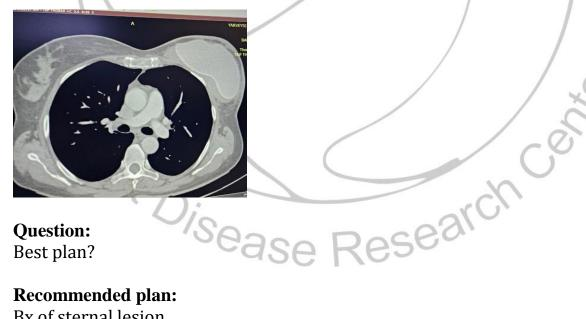

Question: Best plan?

Recommended plan:

Bx of sternal lesion Continue chemotherapy after that PET