Date: 12.04.2025; 1404/01/23

Patient's Name: S.K

Responsible Physician: Dr. Elahi

Patient presentation:

31 Y/O F

FH:

3rd degree positive for breast cancer Bone marrow cancer in father Left breast lower central invasive ductal carcinoma 35mm ER 90% PR 20% HER-2 NEG Ki-67 20% Ln biopsy was not done

During chemotherapy was referred to us

Metastasis: NEG

After chemotherapy surgery was performed: left BCS + SLNB $(1/3) - \rightarrow$ ALND

+ Re-excision inferior and lateral margins

Pathology:

Mucinous carcinoma 10mm residue, DCIS +, lateral margin 7mm mucinous cancer touched one focus of final margin, ALND 0/13



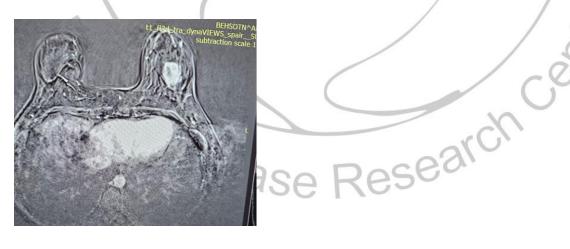

Question:

Best plan?

Recommended plan:

Bilateral prophylactic mastectomy Endocrine therapy and screening for other family members.

do, Disease Research Ces