

Date: 12.04.2025; 1404/01/23

Patient's Name: P.SH

Responsible Physician: Dr. Sarkardeh

Patient presentation:

44 Y/O F

Right breast CA:

36*34 11-12oc B5 + axillary LAP

CNB:

Invasive ductal carcinoma Grade2 ER- PR- HER2 3+ Ki67 15%

FNA:

+ For malignancy

WBBS:

Bone metastasis: T1, T12, L1, L2

After 16 sessions neoadjuvant chemotherapy

Responded to chemotherapy



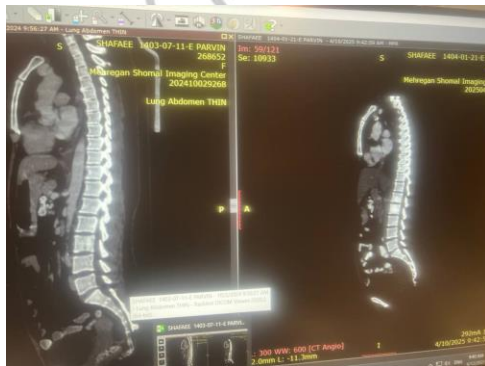

Question:

Best plan?

Recommended plan:

Continue Herceptin. Surgery only if the patient desires surgery