

Date: 12.04.2025; 1404/01/23

Patient's Name: SH.H

Responsible Physician: Dr. Omranipour

Patient presentation:

37 Y/O F

1402:

Right breast mass 12oc

CNB:

Low grade spindle cell/ benign phyllodes

Excision: fibromatosis

1403:

Right breast mass 35*5 12 oc

Excision: fibromatosis

Medial margin: involved 10 mm

Other margins: free



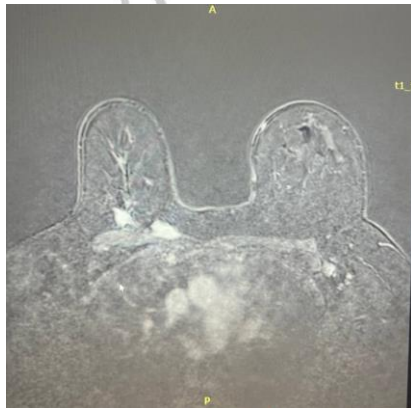

Question:

Best plan?

Recommended plan:

Re-excision and RT