

Date: 30.11.2024 ; 1403/09/10

Patient's Name: LM

Responsible Physician: Dr. Esfandbod

Patient presentation

A 43 Y/O F with left breast mass

US: Lt .breast 8 o'clock, 21*15 mm (B 4a)

MRI:

Lt. breast (B4)

CNB :

Lt. 8 o'clock: atypical lobular hyperplasia

Lt. 10 o'clock: benign breast parenchyma ,FCC

The result was reviewed :

Lt. 8 o'clock: LCIS, classic type

Lt. 10 o'clock: mild usual ductal hyperplasia, FCC



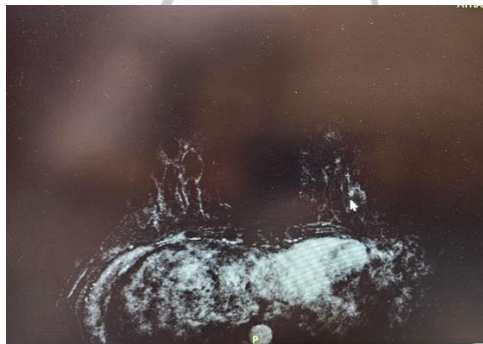

Breast MRI shows mass in left breast

Question:

Next plan?

Recommended plan:

Surgery, excision of masses