

**Date: 23.11. 2024 ; 1403/09/03**

**Patient's Name: FM**

**Responsible Physician: Dr. Majidinezhad**

**Patient presentation:** A 38 Y/O F presented with large tumor in her right breast / skin involvement /cervical node involvement

**Biopsy: IDC /ER-/PR-/Her2:2+**

**Bone Scan:**

**Metastatic**

She was referred for NAC, but tumor was causing a wound.



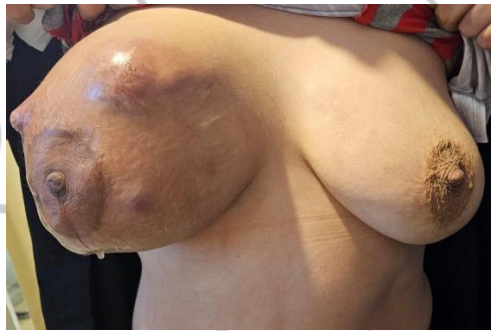

*The photo shows the tumor.*

**Question:**

The next plan ?

**Recommended plan:**

Systemic therapy And palliative surgery is possible