

Date: 26.10.2024; 1403/08/05

Patient's Name: A.S

Responsible Physician: Dr.Esfandbod

Patient presentation: A 71-year-old woman, known case of right breast cancer and mastectomy and endocrinotherapy from 1 year ago.

PET scan: Metabolically active pulmonary nodule in anterior segment of Right Upper Lobe suggestive of metastasis.

Question:

What is the next treatment plan?

Recommended plan:

- Follow up.



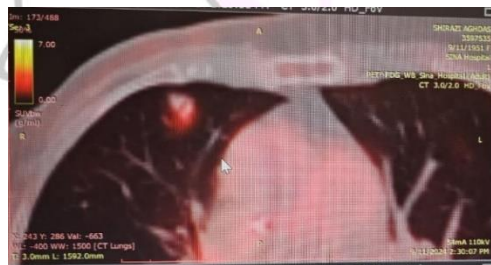

Figure 1: PET SCAN shows pulmonary nodule.

Breast Disease Research Center