

Date: 19.10.2024; 1403/07/28

Patient's Name: S.M

Responsible Physician: Dr.Sarkarde

Patient presentation: A 39-year-old woman with right breast Subclavian mass.

Sonography:

Multiple round non-reactive lymph nodes in right axillary & right subclavian

Mammography: BIRADS: 2.

MRI (thorax):

Multiple lymph nodes with diffuse size up to 4 cm in right axillary.

MRI (breast):

Multiple lymphadenopathies in right Axilla (BIRADS: 4b).

CMB:

Lymphoid tissue with paracortical Expansion.

Question:

What is the next treatment plan?

Recommended plan:

- Excisional biopsy



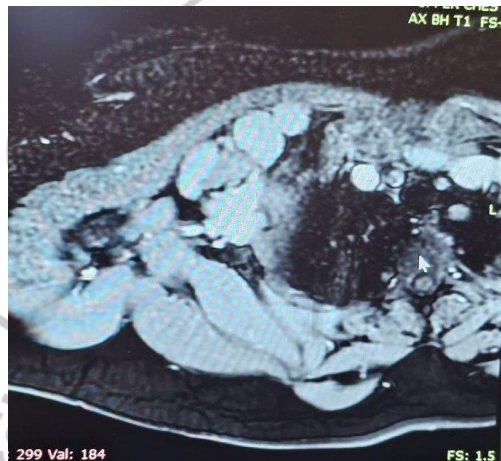

Figure 1: MRI lymph adenopathy in Axilla.