

Date: 27.04.2024; 1403/02/08

Patient's Name: Z.J

Responsible Physician: Dr.Foroutan

Patient presentation: A 48-year-old woman has undergone chemotherapy for locally advanced breast cancer (Triple Negative, Ki67:18%, attached to the muscle) the primary tumor responded briefly, but the Axilla did not respond.

Question:

What is the next treatment plan?

Recommended plan:

- Surgery



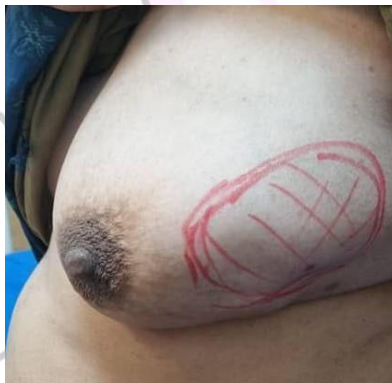

Figure 1: Shows breast mass.

Breast Disease Research Center