

Date: 17.02.2024; 1402/11/28

Patient's Name: N.S

Responsible Physician: Dr.Omranipour

Patient presentation: A 36 year-old woman who had a right stable mass in for 6-7 years. Due to tumor enlargement she underwent lumpectomy.

Pathology: Fibroadenoma with low-grade DCIS, Grade: 2, ER: positive.

Question:

What is the treatment plan?

Recommended plan:

- 1- Mammography
- 2- MRI and re-excision for clear margin



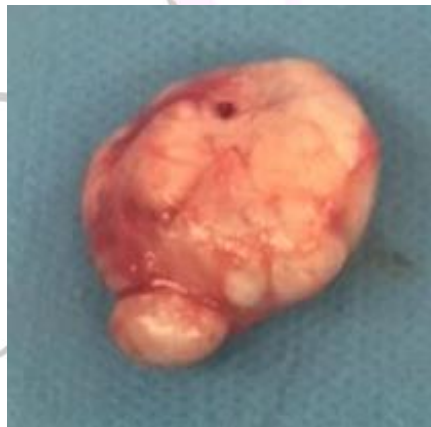

Figure1: Resected mass.

Breast Disease Research Center