

**Date:** 27.01.2024; 1402/11/07

**Patient's Name:** M.N

**Responsible Physician:** Dr.Omranipour

**Patient presentation:** A 49 year-old woman who underwent 4 sessions of NAC, left MRM (ILC, ER: positive, PR: positive, HER-2: negative), Chemotherapy, Radiotherapy, Tamoxifen and Letrozole intake in year 1395. Now she has a mass in Mastectomy bed. She had resection of Rib and Mastectomy bed, she has taken Palbociclib and Faslodex and Rise of CA15-3.

**Biopsy:** Metastasis of ILC, HER-2: triple positive.

**Metastasis workup:** Gastrointestinal source or Pancreas.

MDT recommended Diagnostic laparoscopy: Metastatic breast cancer to Peritoneum.

**Question:**

What is the plan for systemic treatment?

**Recommended plan:**

- 1- Palliative Chemotherapy
- 2- Hormone therapy

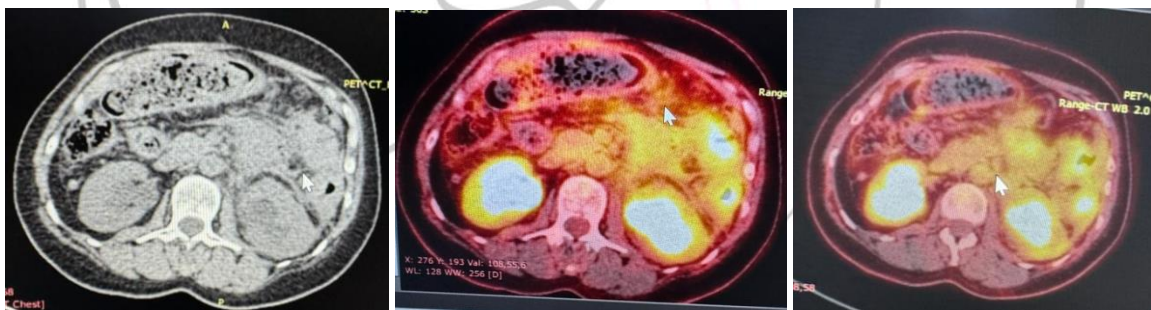

Figure 1, 2 & 3: PET CT shows seeding.

Breast Disease Research Center