

**Date:** 15.06.2024; 1403/03/26

**Patient's Name:** M.M

**Responsible Physician:** Dr.Ebrahimi

**Patient presentation:** A 14 year old teenager with rapid growth in both breasts in less than a year, resulted in Gigantomastia causing multiple difficulties for her

**Sonography:** Completely normal, BIRADS: 2.

**MRI:** Completely normal.

**Question:**

Does she need more evaluation prior to reduction Mammoplasty?

**Recommended plan:**

- 1- Endocrinology consultation
- 2- Rule out thyroid disorders
- 3- Surgery after r/o above

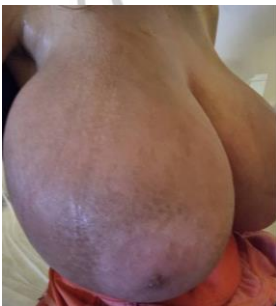

*Figure 1: Gigantomastia.*

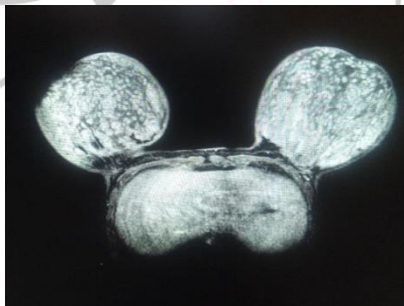

*Figure 2: MRI shows a giant Breast without Pathologic lesion.*