

Date: 08.06.2024; 1403/03/19

Patient's Name: K.F

Responsible Physician: Dr.Alipour

Patient presentation: A 56-year-old woman who undergone vacuum biopsy of the right breast under stereotaxic guidance due to suspected microcalcification of the right breast. Intraductal papilloma and LCIS is reported in pathology.

Question:

What is the best treatment plan?

Recommended plan:

- 1- Bilateral breast MRI to assessed the lesion
- 2- If suspected lesions are seen excision is recommended

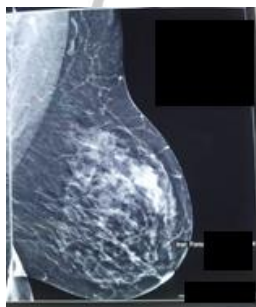

Figure 1: Mammogram suspicious microcalcification.

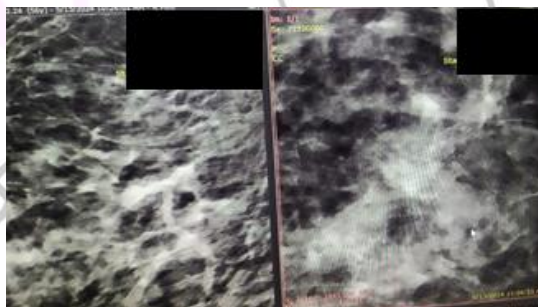

Figure2: Specimen mammogram shows microcalcification.

Breast Disease Research Center