Date: 23.12.2023; 1402/10/02

## Patient's Name: S.S

## Responsible Physician: Dr.Sarkarde

Patient presentation: A 37 year-old woman who had a right breast mass (IDC, negative, PR: negative, HER-2: negative, Ki67: 5%) in year 1399. She underwent Neoadjuvant Chemotherapy, BCS, SLNB and then Radiotherapy. She had recurrence in year 1401 and underwent MRM (Tumor size: 15\*15mm, ER: negative, PR: negative, HER-2: negative, Ki67: 22%) and then 12 session Xeloda.
Since 3 month ago skin lesions have appeared.
Biopsy: ER: negative, PR: negative, HER-2: negative, Ki67: 42%.
PET scan: High up take in lung.

## Question:

Is she candidate for surgery?

## **Recommended plan:**

Biopsy from lung, if it's negative, then surgery.

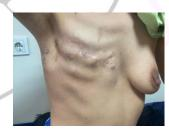

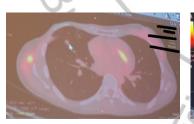

Figure1: Skin lesion.

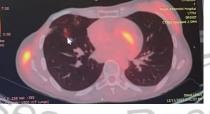

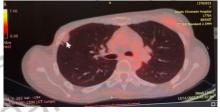

Figure 2, 3 & 4: Lung lesion in PET scan.