

Date: 09.12.2023; 1402/09/18

Patient's Name: S.E

Responsible Physician: Dr.Esphandbod

Patient presentation: A 41 year-old woman with multiple ulcers in both breast since 5 years ago.

Biopsy of skin: Poorly differentiated carcinoma.

IHC: ER: positive, PR: positive, HER-2: negative, Ki67: 35%.

Question:

What is the treatment plan?

Recommended plan:

- 1- Sonography
- 2- Mamography
- 3- And PET scan of both breasts.



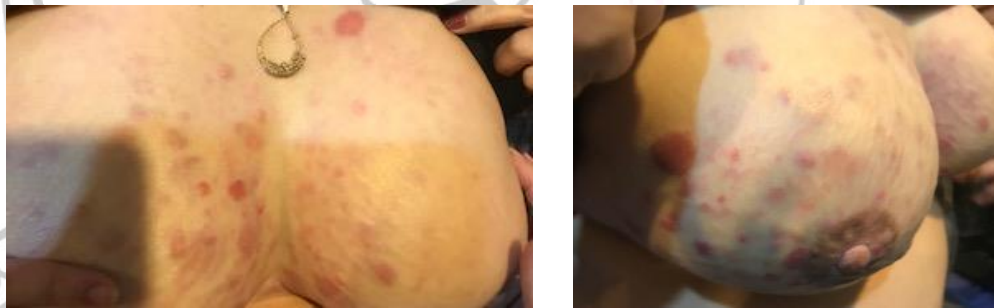

Figure 1 & 2: Skin lesion.