

**Date:** 09.12.2023; 1402/09/18

**Patient's Name:** N.G

**Responsible Physician:** Dr.Esphandbod

**Patient presentation:** A 52 year-old woman with right Breast metaplastic cancer who underwent BCS in year 1400 and Chemotherapy then Radiotherapy until 6/1401.

**Mammography:** Focal asymmetry in left Breast, post op change in right Breast.

**Sonography:** Left breast, BIRADS: 4.

**Question:**

Is it metastatic of right breast or new?

**Recommended plan:**

- Biopsy of left breast.

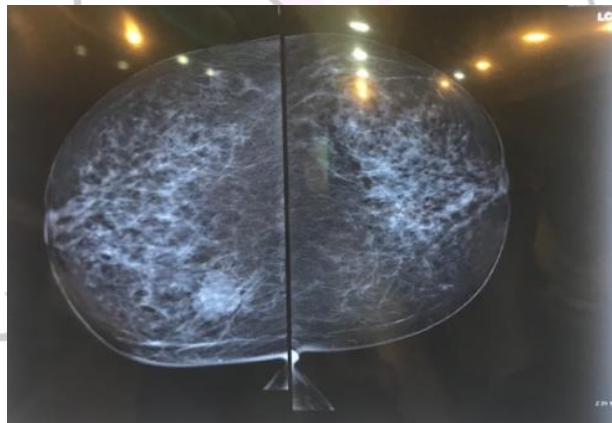

*Figure 1: Mammogram.*

Breast Disease Research Center