

Date: 02.12.2023; 1402/09/11

Patient's Name: N.M

Responsible Physician: Dr.Babaei

Patient presentation: A 42 year-old woman with right Breast cancer. She underwent Mastectomy and TE 420 CC.

Pathology: IDC, 2 masses, Tumor size: 20mm & 30mm, Grade: 2, ER: positive, PR: positive, HER-2: negative, Ki67: 8%, dermal involvement w/o LVI (skin and nipple), Epiderm is free, SLNB: 0/3, NSLN: 0/2.

Question:

Does she need Radiotherapy?

Recommended plan:

- Radiotherapy is not recommended.



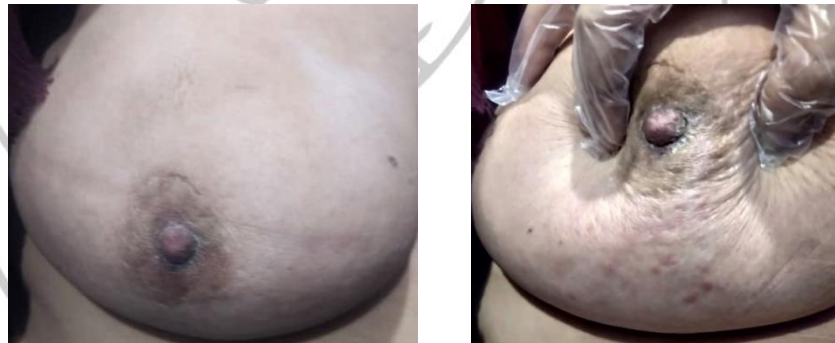

Figure 1 & 2: Breast after reconstruction.