Date: 02.12.2023; 1402/09/11

Patient's Name: M.M.

Responsible Physician: Dr. Alipour

Patient presentation: A 63 year-old woman known case of Breast cancer who underwent right BCT (IDC), SLNB, Chemotherapy, Radiotherapy and Hormone therapy (for 5 years) 16 years ago. Now she has pain in right Breast.

CNB: IDC, ER: positive, PR: positive, Ki67: 20%, HER-2: negative.

MRI: Mass, 70 * 50mm, UOQ. PET scan: mediastinal node.

Question:

What is the next plan?

Recommended plan:

- 1- Endobronchial Ultrasound (EBUS)
- 2- Palbociclib & Aromatase Inhibitor
- 3- Based on EBUS result decide for surgery

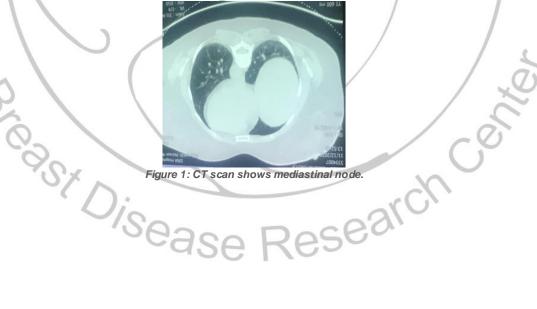

Figure 1: CT scan shows mediastinal node.