

Date: 02.12.2023; 1402/09/11

Patient's Name: M.H

Responsible Physician: Dr.Ebrahimi

Patient presentation: A 52 year-old woman known case of cancer who underwent left BCT, SLNB and xRadiotherapy in 1397. She has skin discoloration since 2 month ago. She underwent Mastectomy with margin of 3 cm, 20 days ago. A small round lesion showed up on superior flap and Mastectomy bed since 2 weeks ago.

Biopsy: Angiosarcoma.

Question:

What is the next plan?

Recommended plan:

- 1- Resection.
- 2- Adjuvant Radiotherapy is also possible.



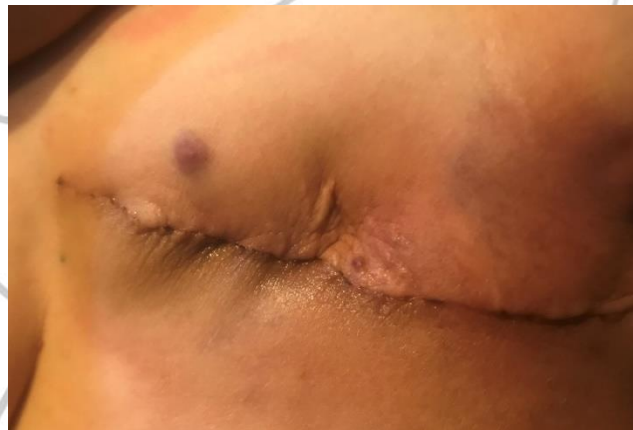

Figure 1: Skin lesion in favor of Angiosarcoma.