

Date: 25.11.2023; 1402/09/04

Patient's Name: K.S

Responsible Physician: Dr.Memari

Patient presentation: A 38 year-old woman presented with left Breast mass and Erythema. She had no response to Anti-biotic and Steroid.

CNB: Chronic and active Inflammation, Granulomatous Mastitis.

Question:

What is the next plan?

Recommended plan:

- Referred to IGM Clinique.



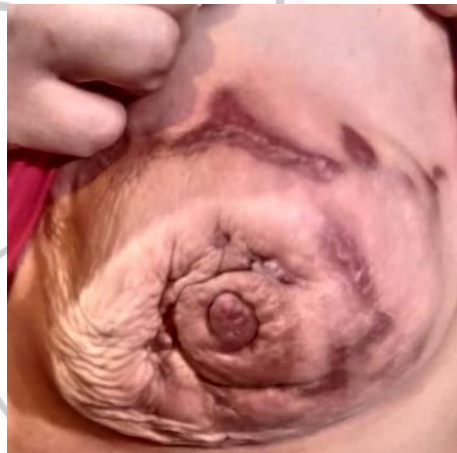

Figure 1: Breast mass and Erythema.

Breast Disease Research Center