

Date: 20.01.2024; 1402/10/30

Patient's Name: Z.E

Responsible Physician: Dr.Mohammadi

Patient presentation: A 40 year-old woman known case of left breast IDC, ER: negative, PR: negative, HER-2: negative, Ki67:90%. She had progress under Chemotherapy and underwent wide Resection.

Pathology: Margins: free, deep margin close but free.
Now she has recurrence in Mastectomy flap, Pdl 1 <1%.

Question:

What is the next plan for treatment?

Recommended plan:

- 1- Pet scan and restaging
- 2- Excision of lesion then Radiotherapy even on an open wound
- 3- Consider a change in Chemotherapy line.



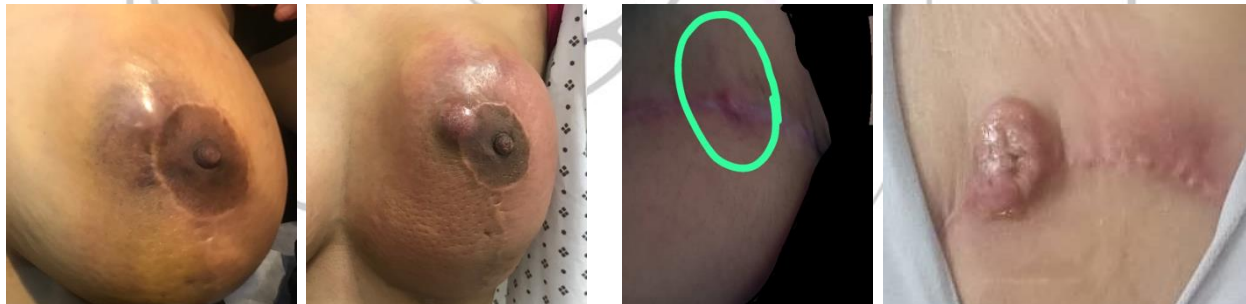

Figure 1 & 2: Breast mass.

Figure 3 & 4: Skin lesion after surgery.