

Date: 09.03.2024; 1402/12/19

Patient's Name: L.H

Responsible Physician: Dr.Omranipour

Patient presentation: A 46 year-old woman with Right breast mass in 9 O'clock.
Pathology: IDC NOS, Tumor size: 22mm, Grade: 3, ER: 90%, PR: negative, HER-2: negative, Ki67: 25%.

CT scan: Metastasis in vertebra.

Bone scan: Metastasis in vertebra.

MRI: Metastasis or Hemangioma.

Question:

Should Metastasis reevaluation be done?

Recommended plan:

- In favor of Hemangioma.



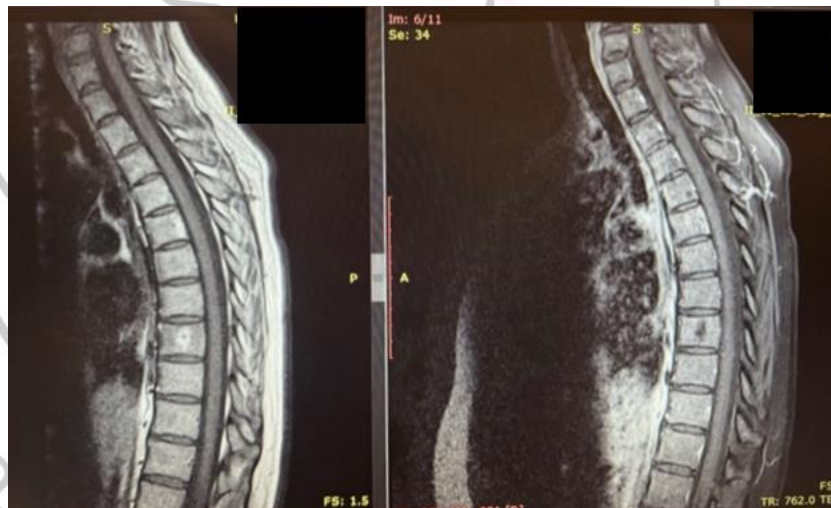

Figure1: MRI shows vertebra Hemangioma