Date: 09.03.2024; 1402/12/19

Patient's Name: J.M

Responsible Physician: Dr.Sarkarde

Patient presentation: A 49 year-old woman with history of ovarian cancer (papillary) in year 1393. PET & CT scan: Lesion in right and left Breast and Liver. Mammography: BIRADS: 0.

Question:

What is the treatment plan?

Recommended plan:

- CNB of Breast lesion

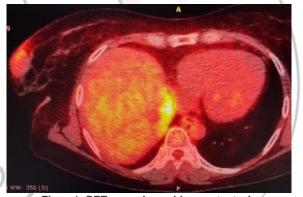

Figure1: PET scan shows Liver metastasis,

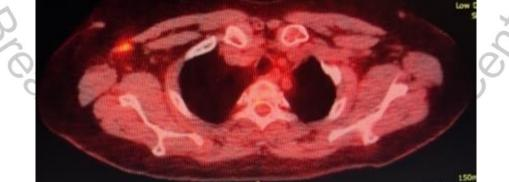

Figure2: PET scan shows Breast and Lymph node.