

Date: 02.09.2023; 1402/06/11

Patient's Name: R.A

Responsible Physician: Dr.Mohagheghi

Patient presentation: A 50 year-old woman with left Breast mass.

CNB: IDC, Luminal A, Ki67: 10%.

Pathology: Tumor size: 15mm, SLNB: 0/2, ALND: 0/6, NSLNB: 0/2.

MRI: One month after surgery right Breast Non-mass Enhancement.

VAB: DCIS and ADH.

Question:

What is the treatment plan for right Breast?

Recommended plan:

- 1- Adjuvant chemotherapy for left breast.
- 2- Surgery for right breast.

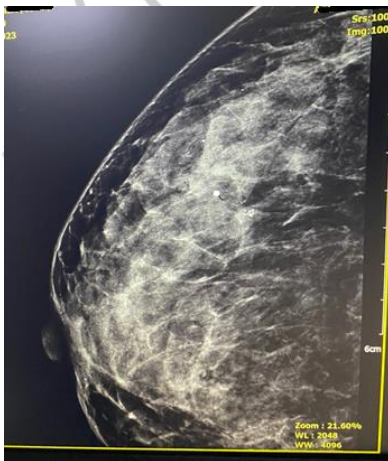

Figure1: Mammography shows Micro-Calcification

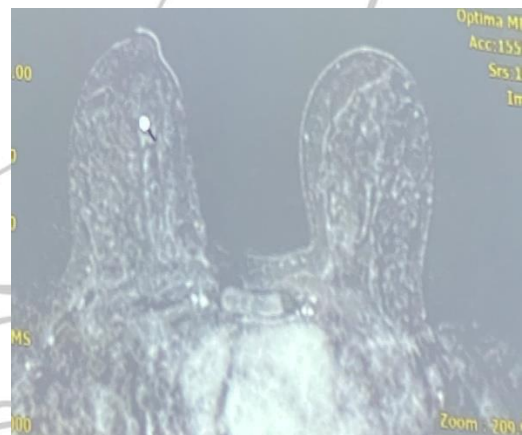

Figure2: MRI shows suspicious lesion