

Date: 26.08.2023; 1402/06/04

Patient's Name: T.A

Responsible Physician: Dr. Omranipour

Patient presentation: A 42 year-old woman with Bilateral Breast cancer.

Pathology: ILC, Luminal, Ki67: 15-30%, with sternum and skin involvement.

Skin Biopsy: Metastatic Breast cancer, E-Cadherin negative.

Mets W/U: Negative.

Question:

Does she need surgery or not?

Recommended plan:

- Systemic therapy

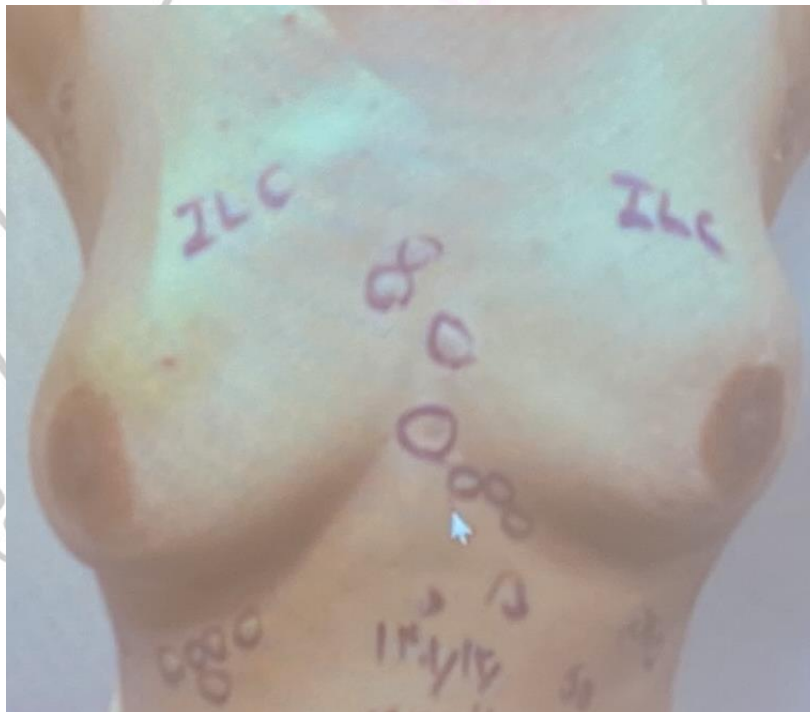

Figure 1: Skin involvement