

Date: 08.04.2023; 1402/01/19

Patient's Name: F.H

Responsible Physician: Dr.Sphandbod

Patient presentation: A 40 year-old woman with left breast cancer and history of surgery 3 times, (BCS and MRM) presented with Locoregional and lung recurrence.
CNB: ER: negative, PR: negative, HER-2: positive.

Question:

What is the treatment plan?

Recommended plan:

1. Local excision
2. Radiotherapy
3. Systemic therapy

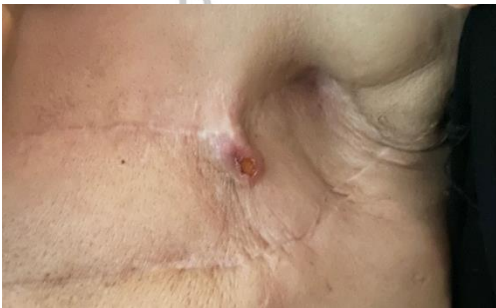

Figure1: Local recurrence.

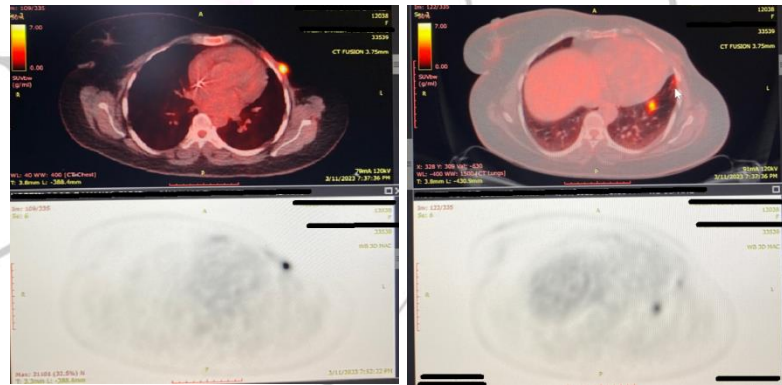

Figure2: Local recurrence on PET scan. Figure3: Lung Mets of PET scan.

Breast Disease Research Center