

**Date:** 13.05.2023; 1402/02/23

**Patient's Name:** M

**Responsible Physician:** Dr. Esphandbod

**Patient presentation:** A 50 year-old woman with left breast cancer, she underwent BCS, chemotherapy and radiotherapy. Last radiotherapy was one and a half year ago. She has left Neoadjuvant chemotherapy ulcer since 3 months ago, despite of local Treatment.

**Question:**

Is biopsy of neoadjuvant chemotherapy ulcer needed?

**Recommended plan:**

Punch biopsy is recommended.



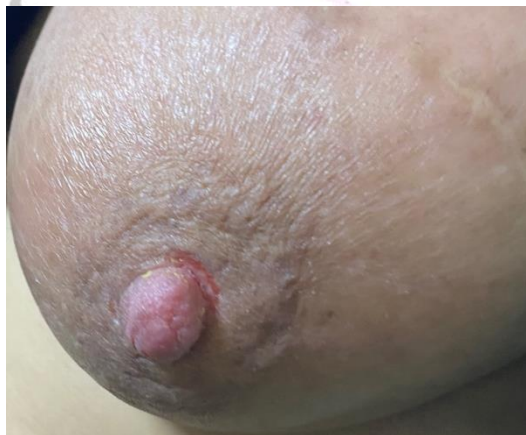

*Figure1: NAC ulcer*

Breast Disease Research Center