

**Date:** 24.06.2023; 1402/04/03

**Patient's Name:** F.O

**Responsible Physician:** Dr.Elahi

**Patient presentation:** A 43 year-old woman with left breast cancer she underwent neoadjuvant chemotherapy and mastectomy in 1401. Now she has recurrence in her right breast.

**Pathology:**

Left: ILC, ALND: 8/10.

Right: ILC, Luminal B.

**Bone scan:** negative.

**CT scan:** Suspicious for multiple bone metastases.

**Question:**

What is the treatment plan?

**Recommended plan:**

1. Bone Scan review
2. Mastectomy
3. Oophorectomy



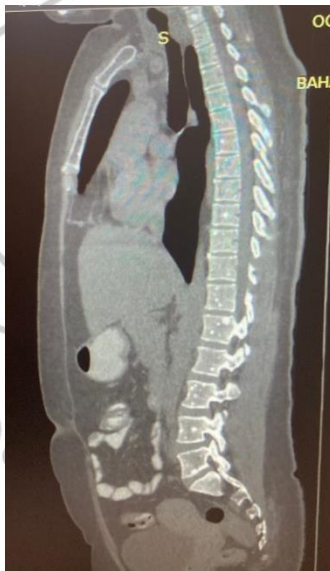

Figure 1: Bone lesions in CT Scan