Date: 17.06.2023; 1402/03/27

Patient's Name: M

Responsible Physician: Dr.Hajimaghsoudi

Patient presentation: A woman with right breast Inflammatory Breast Cancer. CNB:

Breast: breast tissue ALN: IDC, ER: negative, PR: negative, HER-2: negative, Ki67: 18%. Bone Scan: Degenerative joint disease (DJD) CT scan: Suspicious Liver Mets

Question:

What is the treatment plan?

Recommended plan:

- 1. Liver MRI
- 2. Chemotherapy

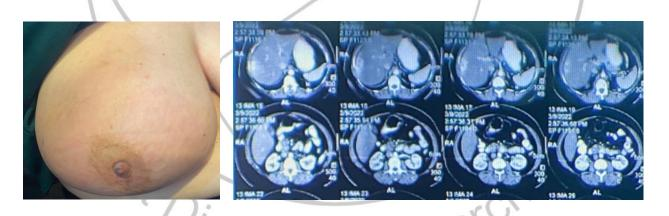

Figure 1: Inflammatory Breast Cancer

Figure 2: Suspicious Liver Metastasis