Date: 27.05.2023; 1402/03/06

Patient's Name: S.A.

Responsible Physician: Dr. Assarian

Patient presentation: A 40 year-old woman with left Breast Multifocal Lesion and

Microcalcification.

CNB: IDC, ER: 70%, PR: negative, HER-2: negative, Ki67: 40%.

CT scan of lung: 3 peripheral Nodule.

Question:

What is the treatment plan?

Recommended plan:

1. Consultation for Lung nodule biopsy

2. Ignore CT scan and Surgery is recommended

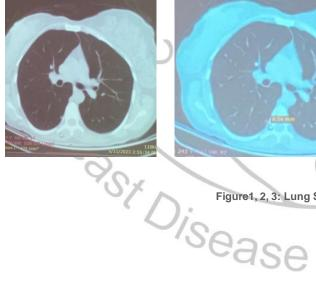

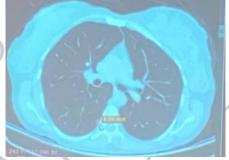

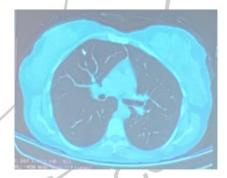

Researck Figure1, 2, 3: Lung Suspicious Nodules.