

Date: 20.05.2023; 1402/02/30

Patient's Name: Z.A

Responsible Physician: Dr. Tavakoli

Patient presentation: A 22 year-old woman with left Breast cancer.

CNB: IDC, ER: positive, PR: positive, HER-2: positive, Ki67: 30%.

Question:

What is the plan for Axilla?

Recommended plan:

1. Finish Chemotherapy course
2. ALND review
3. Suspicious LN wire excision

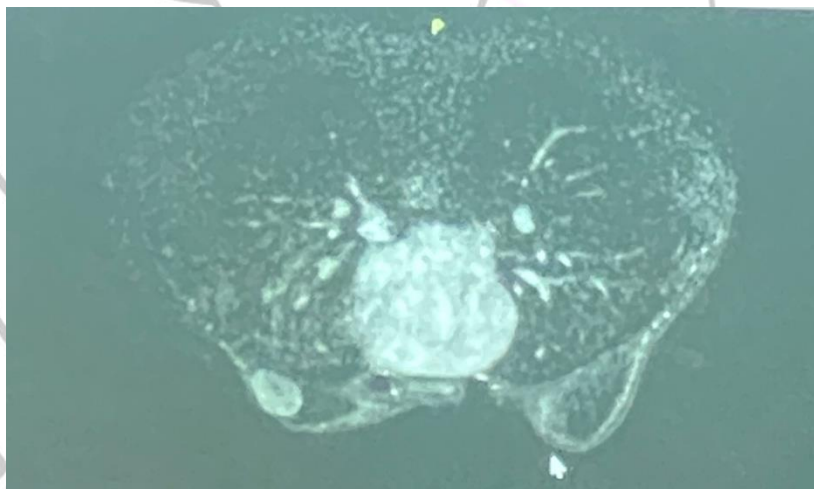

Figure1: Primary Lesion and contralateral Suspicious Lesion