

Date: 18.11.2023; 1402/08/27

Patient's Name: M.S

Responsible Physician: Dr.Elahi

Patient presentation: A 52 year-old woman without family history.

Ph/E: Normal

Screen Mammography: Right inner center calcification, BIRADS: 4b.

Sonography: Bilateral cyst and Duct Ectasia.

Stereotactic Vacuum assisted Biopsy: Right upper flat epithelial atypia, classic LCIS.

MRI: No enhancement and no mass

Review of imaging:

Focal Magnification View:

Right central and UIQ amorphous calcification,
Left UOQ Calcification, BIRADS: 3.

Question:

Does she need surgery or Hormone therapy?

Recommended plan:

- Close follow up and Hormone therapy,
- Or
- Bilateral Mastectomy (optional).

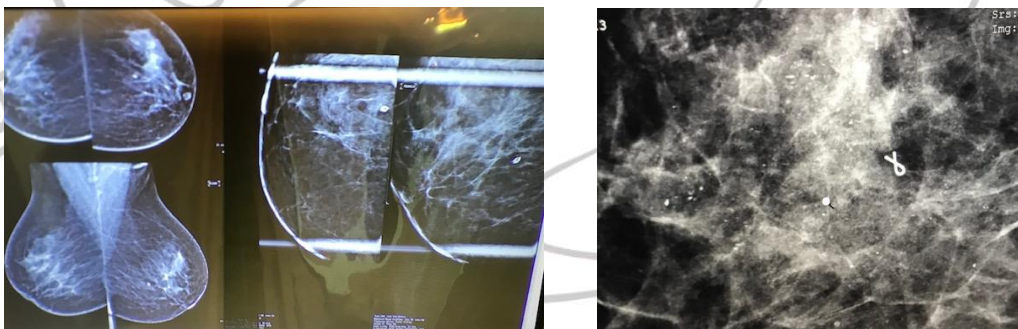

Figure 1, 2: Mammography.