Date: 18.11.2023; 1402/08/27

Patient's Name: MD

Responsible Physician: Dr.Esphandbod

Patient presentation: A 41 year-old, woman with locally advanced right Breast

cancer.

IHC: ER: 70%, PR: positive, HER-2: triple positive, Ki67: 40%.

PET scan:

Multiple nodes in Mediastinum, Neck and Axilla. Highly suspicious to lung metastasis.

Bone metastasis.

Question:

What is the treatment plan?

Recommended plan:

- Anti HER-2, Hormone therapy and ovary suppression.

Or

- Anti HER-2 and Chemotherapy (Taxol)

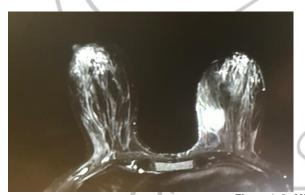

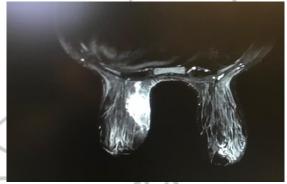

Figure 1, 2: MRI of Breast.