

Date: 11.11.2023; 1402/08/20

Patient's Name: T.A

Responsible Physician: Dr.Omranipour

Patient presentation: An 82 year-old woman that underwent left BCS 20 years ago; and Radiotherapy and Hormone Therapy for 5 years. 2 months ago, an ulcerative node was seen in left axilla with discharge.

Mammography: 3 masses in left Breast and Axilla.

CNB: IDC, ER: 100%, PR: negative, HER-2: triple positive, Ki67: 35%.

NAC, PCOMRES.

PET scan: No Metastases, Normal.

Question:

Is she candidate for nonsurgical management?

Recommended plan:

- No, Mastectomy is recommended.

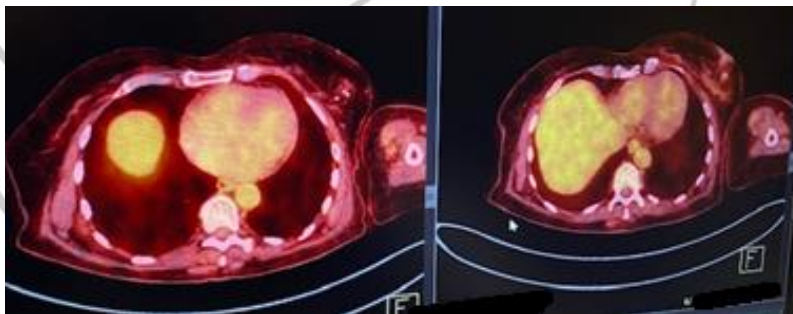

Figure 1 & 2: PET CT scan is normal.