

**Date:** 11.11.2023; 1402/08/20

**Patient's Name:** S.S

**Responsible Physician:** Dr.Esphandbod

**Patient presentation:** A 65 year-old, postmenopausal woman that underwent bilateral Mastectomy and SLNB.

**Physical Exam:** Right mass, T1, N(-).

**CNB:** ILC, ER: positive, PR: negative, HER-2: negative, Ki67: 20%.

**Pathology:**

Right: 2 tumors, 20mm and 10mm,

Left: Atypia,

SLNB: Negative.

**Question:**

Does she benefit from Chemotherapy?

**Recommended plan:**

- Chemotherapy.

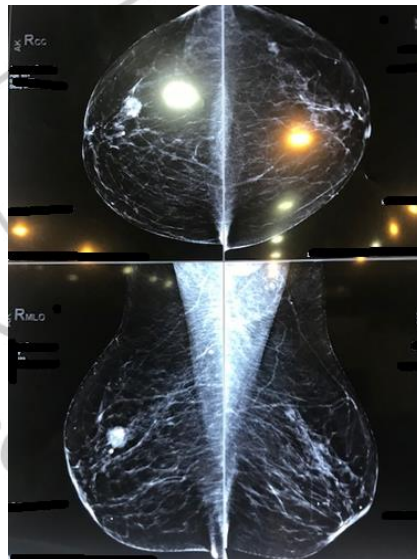

*Figure 1, 2: Erythema and skin lesion.*