

**Date:** 28.10.2023; 1402/08/06

**Patient's Name:** B.A

**Responsible Physician:** Dr.Tavakol

**Patient presentation:** A 71 year-old woman with right Breast cancer.

**Sonography:** 28mm, 9 o'clock, Nodes: negative.

**CNB:** IDC, Grade: 1, ER: 20%, PR: 10% Ki67: 5%, HER-2: triple positive.

**Bone Scan:** Negative.

**CT scan:** Normal.

**Question:**

What is the next plan?

**Recommended plan:**

- 1- Both upfront and Neoadjuvant Chemotherapy accepted.
- 2- She is candidate for Surgery.

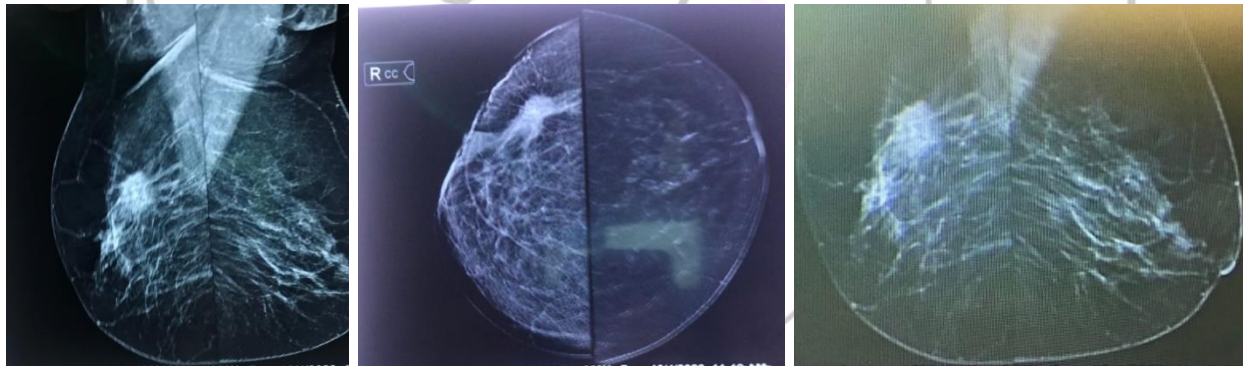

Figure 1, 2, 3: Mammography.

east Disease Research Center