

**Date:** 04.11.2023; 1402/08/13

**Patient's Name:** A.KS

**Responsible Physician:** Dr.Omanipour

**Patient presentation:** A 38 year-old woman known case of Breast cancer.

**CNB:** DCIS, Grade: 3.

**Sonography:** Mass in LOQ of Left Breast.

**Mammography:** Micro-calcification.

**MRI:** Non-mass enhancement in UOQ, segmental distortion in LOQ.

**Question:**

What is the next plan?

**Recommended plan:**

- 1- Review of Pathology
- 2- Mastectomy

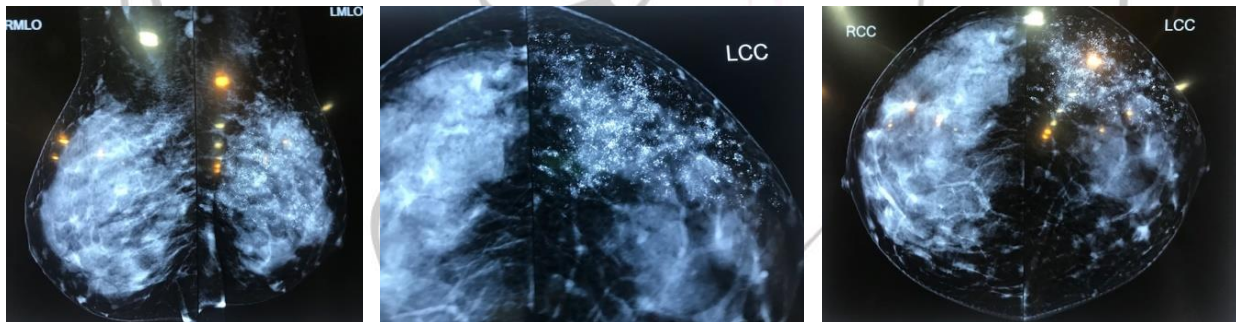

Figure 1, 2, 3: Mammography.

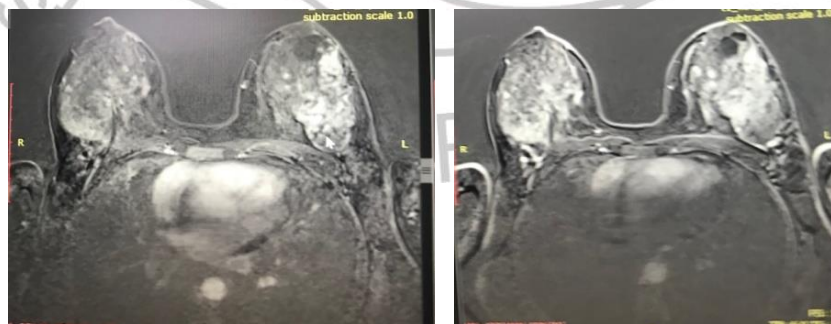

Figure 4, 5: MRI of Breast.