

Date: 28.10.2023; 1402/08/06

Patient's Name: M.GZ

Responsible Physician: Dr.Omranipor

Patient presentation: A 34 year-old woman known case of Breast cancer. She underwent Skin-sparing Mastectomy and SLNB.

Sonography: Right 14mm Breast mass at 11 o'clock.

CNB: IDC, NST, Grade: 2, ER: 100%, PR: 70%, HER-2: negative, Ki67: 15%.

Pathology: Tumor size: 15mm, Grade: 2, SLNB: 0/4, LVI: negative, Margins and Skin: Free.

Question:

Does she need adjuvant treatment?

Recommended plan:

- Due to young age, Chemotherapy is recommended.

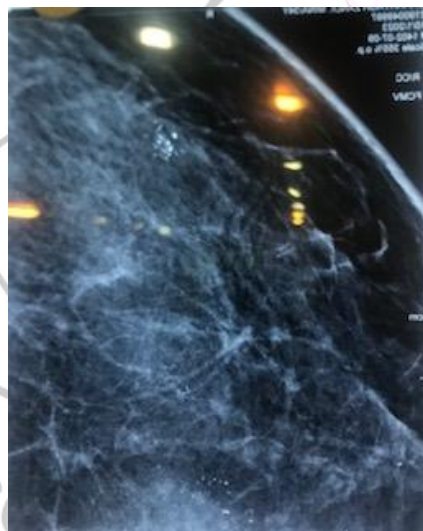

Figure1: Mammography.