

Date: 28.10.2023; 1402/08/06

Patient's Name: G.M

Responsible Physician: Dr.Omanipour

Patient presentation: A 33 year-old woman know case of Relapsing Borderline Phyllodes. She underwent Right Mastectomy and Reconstruction Prosthesis and relapsed.

CNB: Borderline 5-10 M, wide rest, save prosthesis.

Pathology: Malignant Phyllodes, M>10/10, Margins: close.

Question:

What is the treatment plan?

Recommended plan:

- 1- Pectoral Resection
- 2- LD Reconstruction
- 3- Post operational Radiotherapy



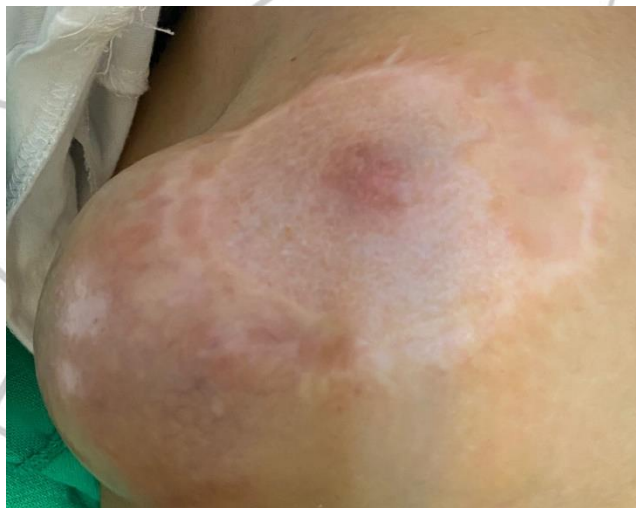

Figure1: Relapse of phyllodes in right breast.