

**Date:** 19.08.2023; 1402/05/28

**Patient's Name:** M.K

**Responsible Physician:** Dr.Sarkardeh

**Patient presentation:** A 50 year-old with positive Family history (her mother in her 50's).

**Physical exam:** Abscess and fistula formation, Fever (Drainage by Drain, Antibiotic therapy)

**CNB:** Left Breast IDC, Triple negative, Ki67: 40%.

**Question:**

- Is chemotherapy feasible?
- Which surgery should be done, Mastectomy or BCS?

**Recommended plan:**

- 1- Neoadjuvant chemotherapy, Antibiotic therapy
- 2- Mastectomy and SLNB



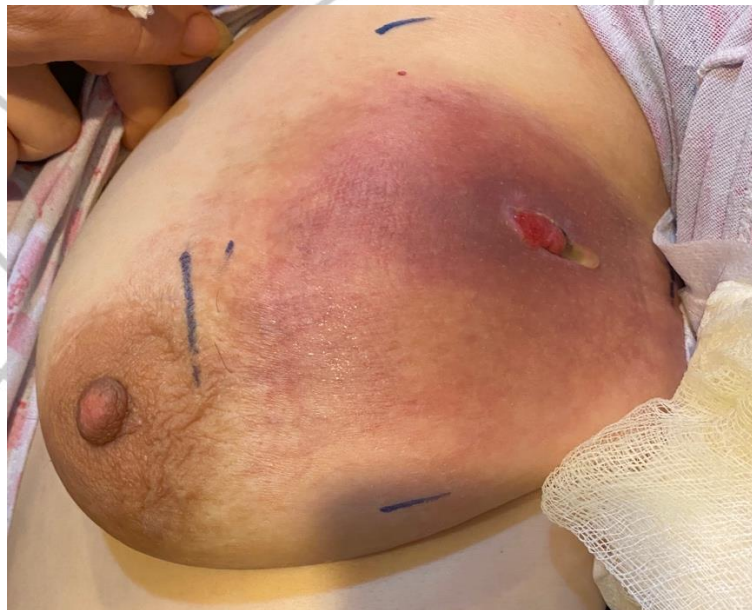

*Figure 1: Abscess and Fistula formation of breast cancer*